Muscles of Forearm (Superficial Layer): Posterior View

SEE ALSO PLATES 439, 447



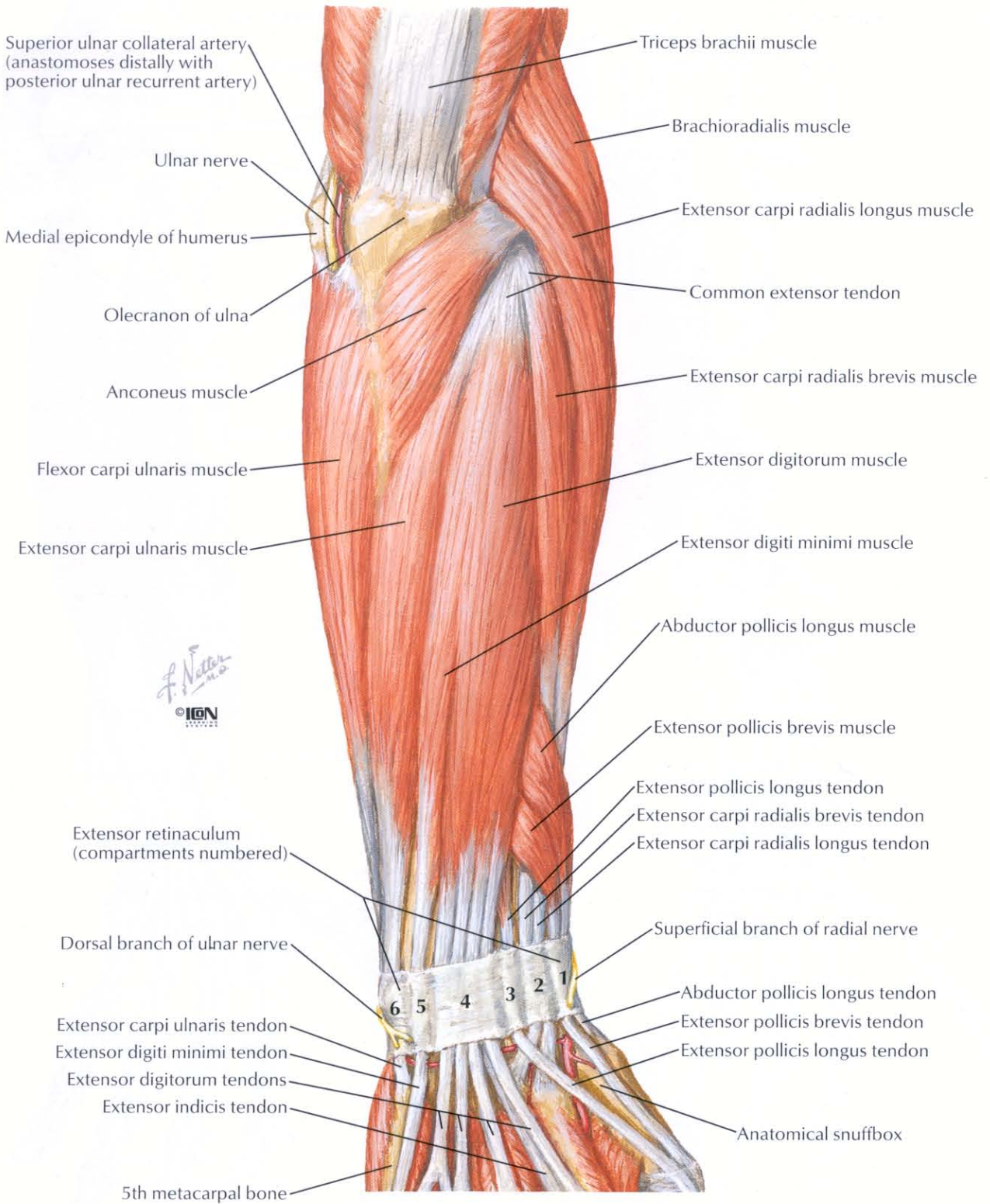

Muscles of Forearm (Superficial Layer): Anterior View

SEE ALSO PLATES 444, 445

